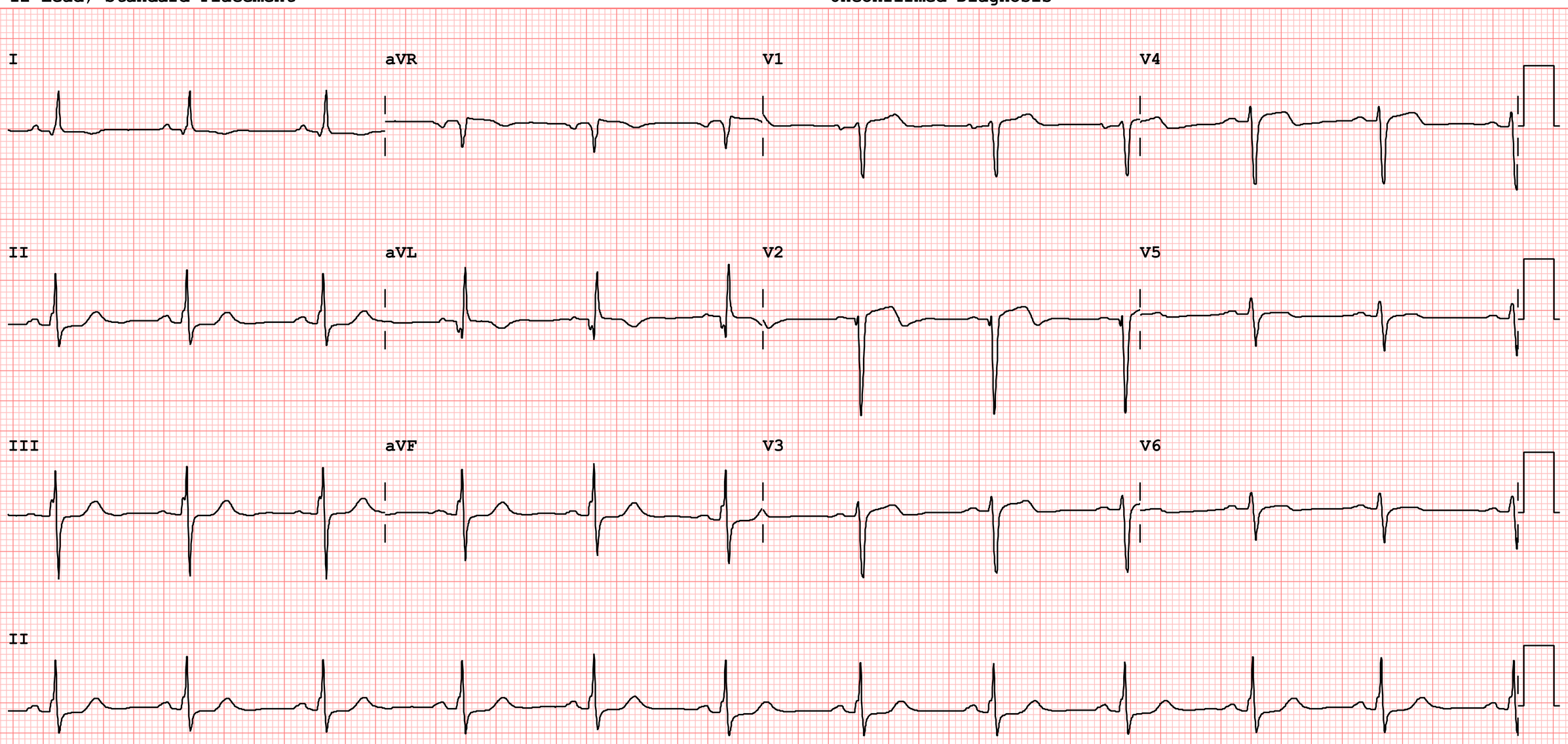
KONGARA VASANTHKUMAR 03/06/2021 09:44:46

51 Years Male SRINIVASA HEART CENTRE,HNK,WGL.

Rate	68	. SINUS RHYTHM.....normal P axis, V-rate 50- 99
RR	882	. ABNORMAL R-WAVE PROGRESSION, LATE TRANSITION.....QRS area<0 in V5/V6
PR	159	. NONSPECIFIC T ABNRM, ANTEROLATERAL LEADS.....T <-0.10mV, I aVL V2-V6
QRSD	103	
QT	404	
QTcB	430	
QTcF	421	
--AXIS--		
P	43	
QRS	19	
T	102	

- ABNORMAL ECG -

12 Lead; Standard Placement Unconfirmed Diagnosis



Device: Speed: 25 mm/sec Limb: 10 mm/mV Chest: 10.0 mm/mV F 60~ 0.15-150 Hz 100B CL? P?